Clinical case n° 3
Fig. 3-01 frontal view



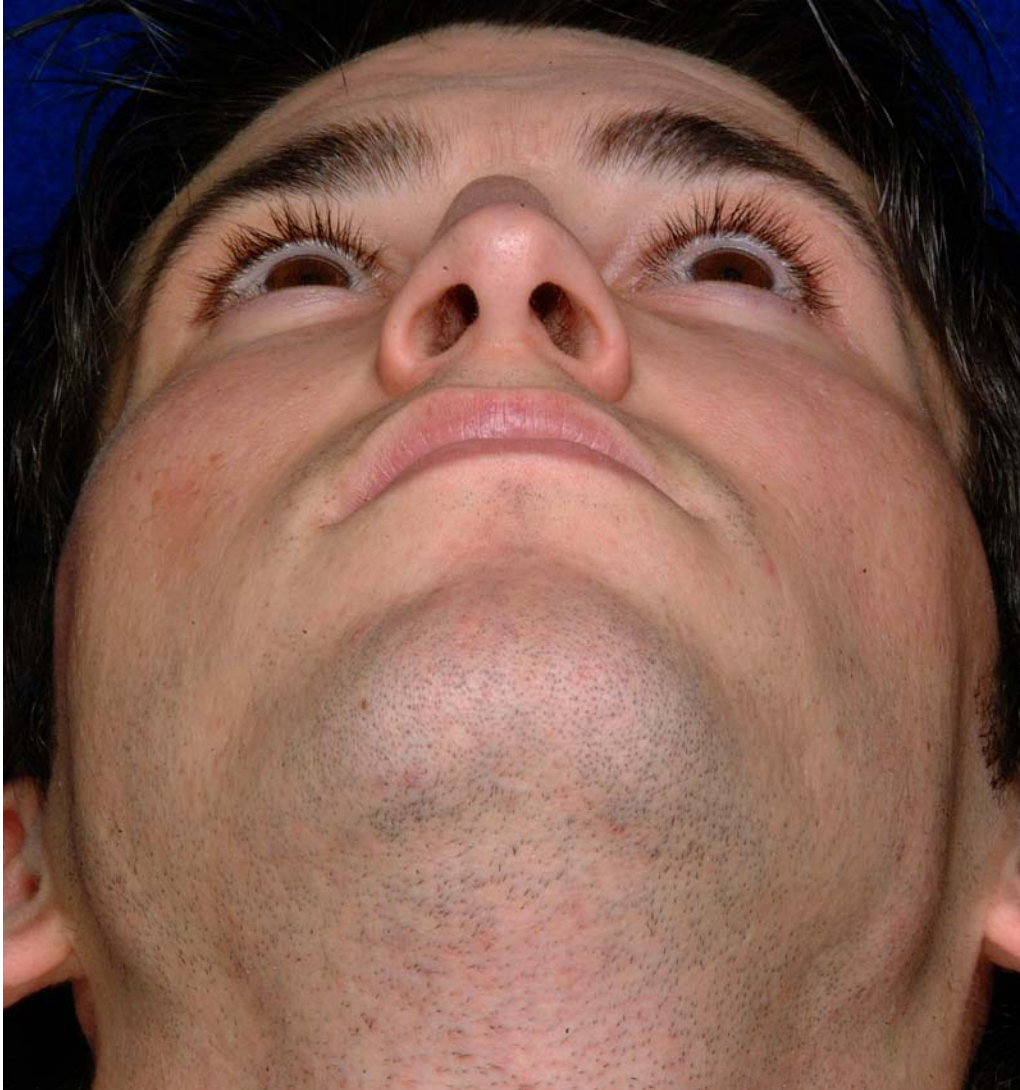

Clinical case n° 3
Fig. 3-02 basal view



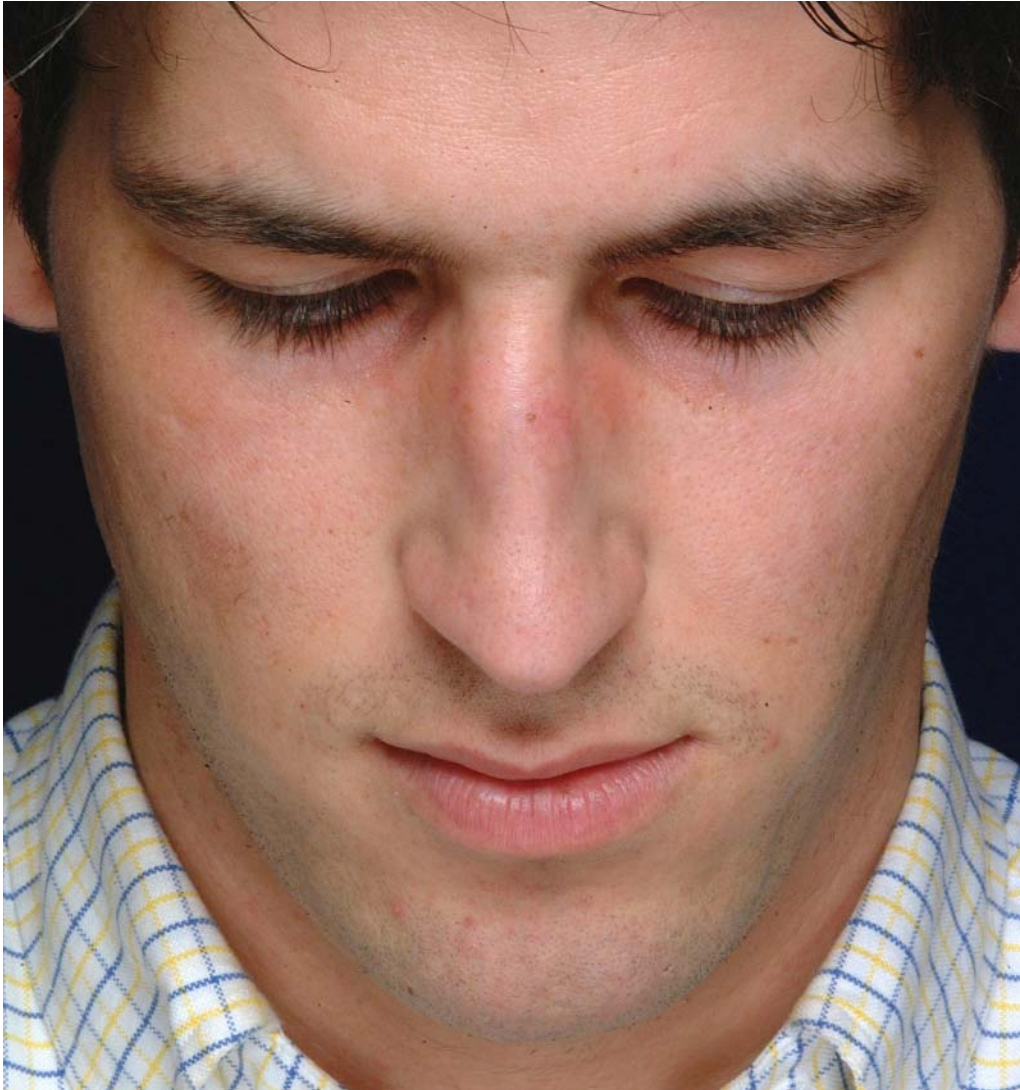

Clinical case n° 3
Fig. 3-03 face down view



Clinical case n° 3
Fig. 3-04 oblique right view



Clinical case n° 3
Fig. 3-05 oblique right view



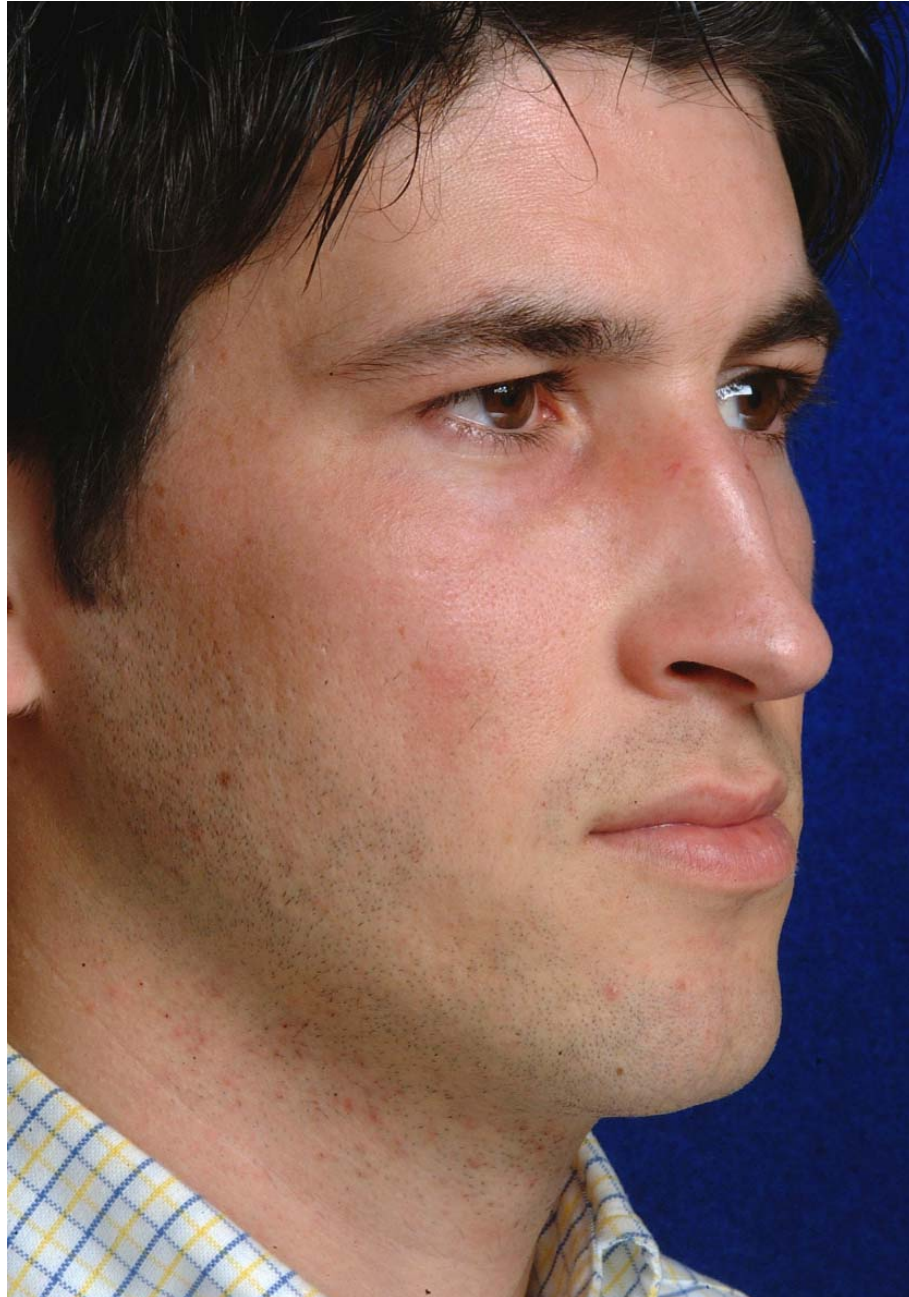

Clinical case n° 3
Fig. 3-06 oblique right view



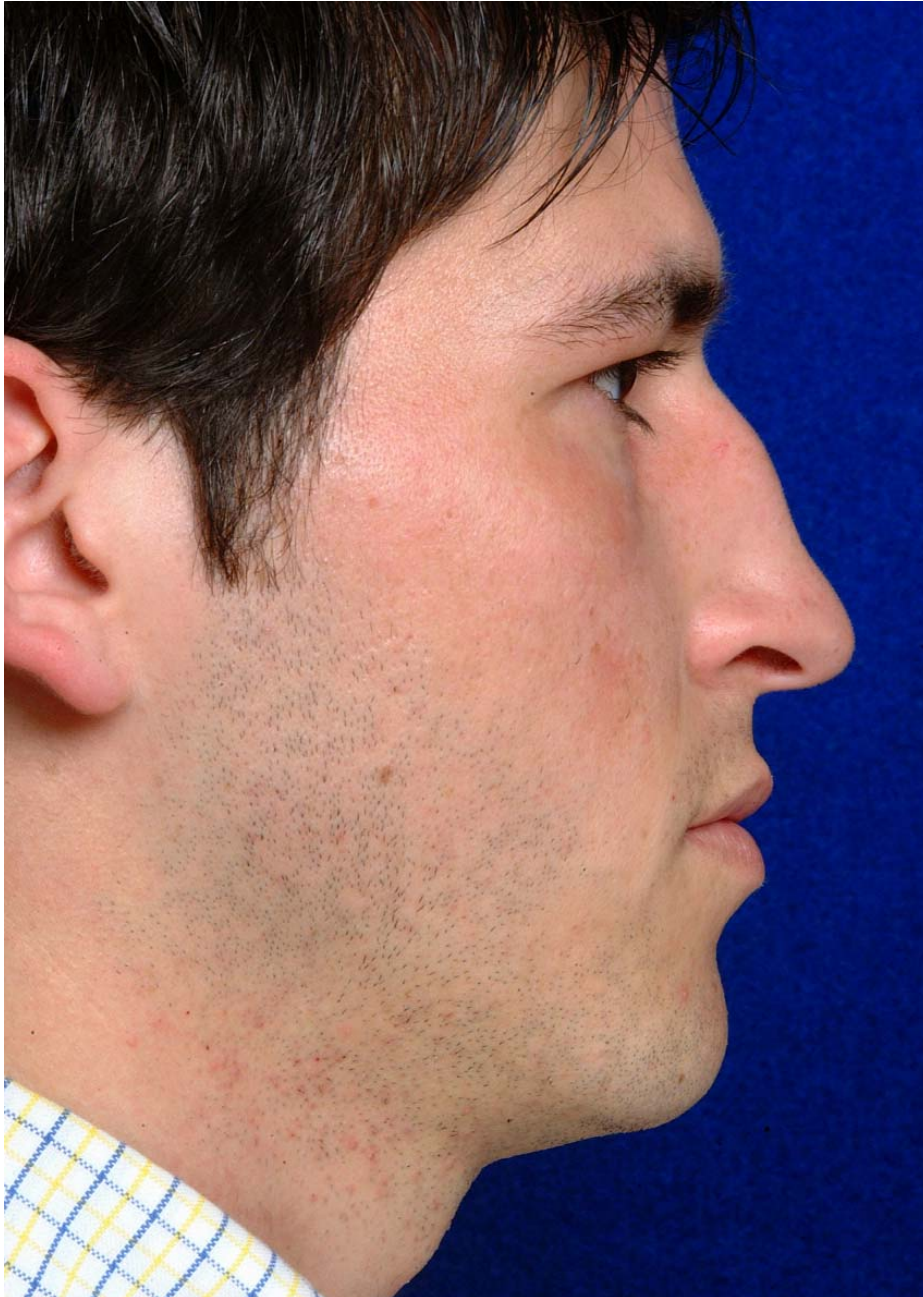

Clinical case n° 3
Fig. 3-07 profile right view



Clinical case n° 3
Fig. 3-08 profile while smiling



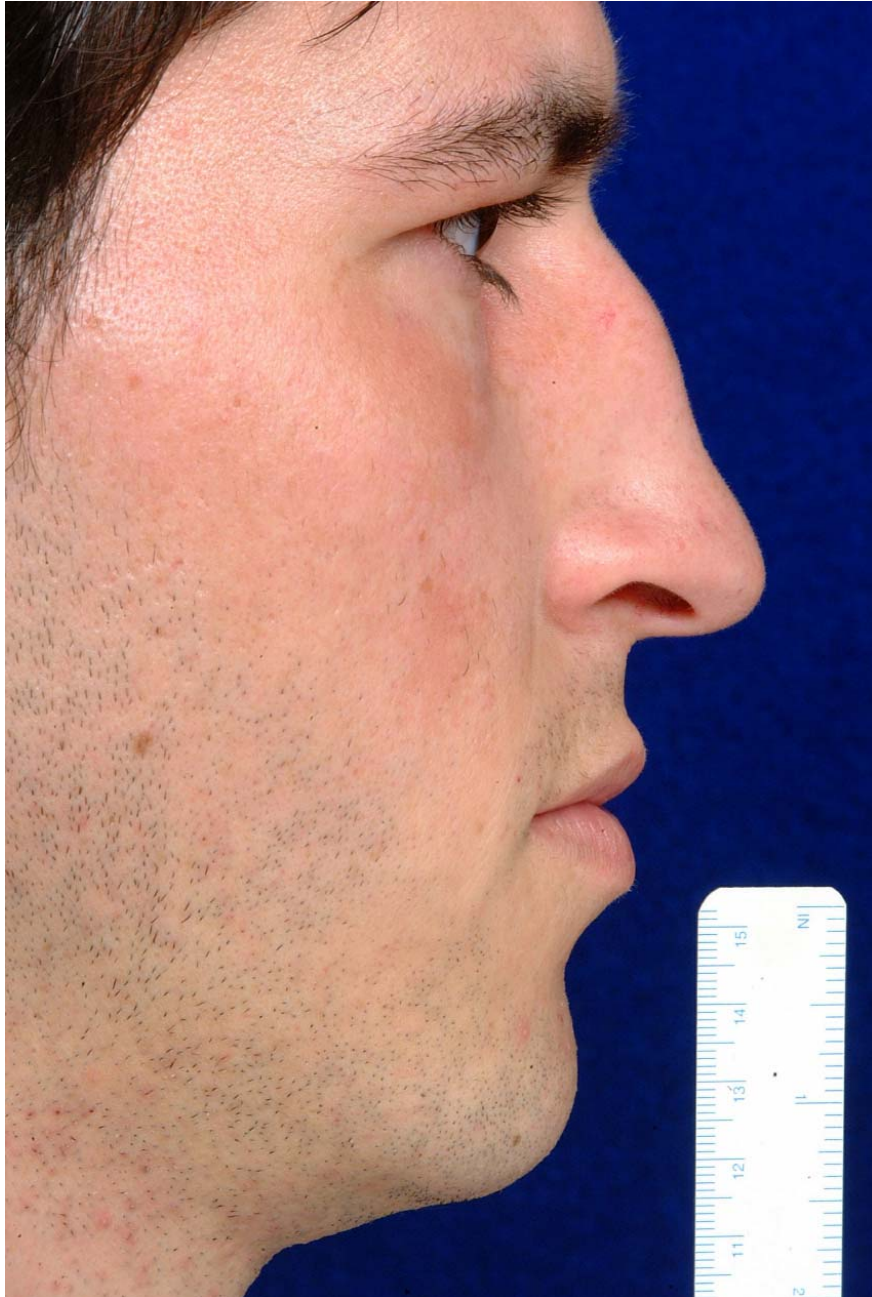

Clinical case n° 3
Fig. 3-09 profile with ruler



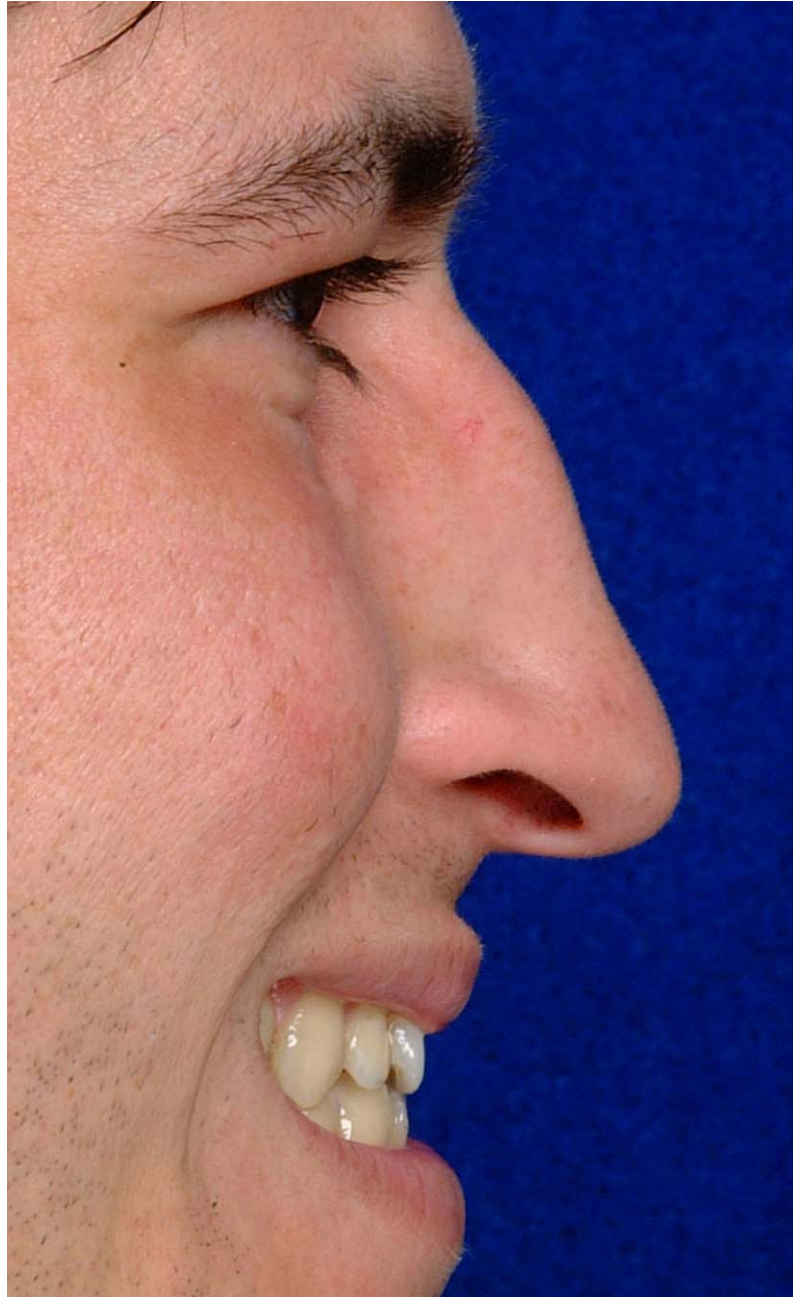

Clinical case n° 3
Fig. 3-10 depressor septi action



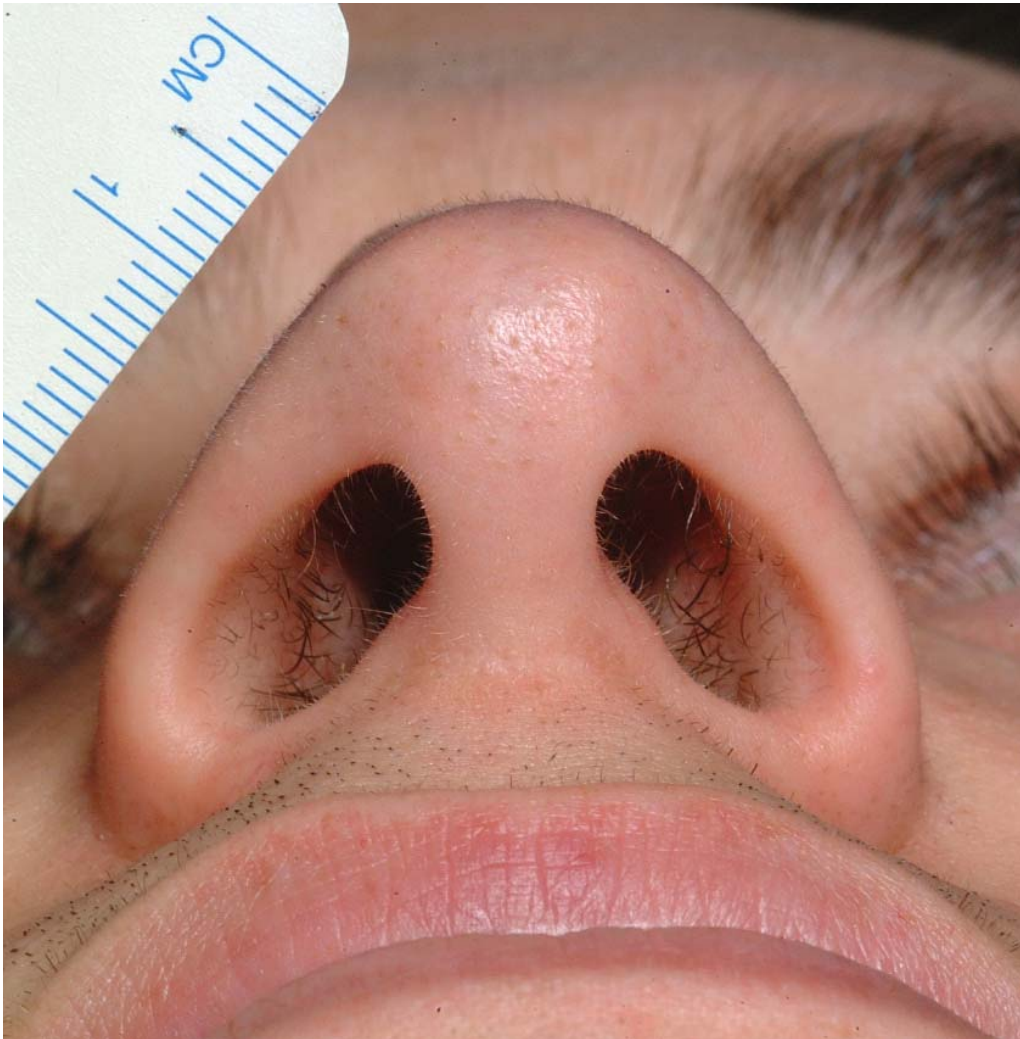

Clinical case n° 3
Fig. 3-11 nasal base view



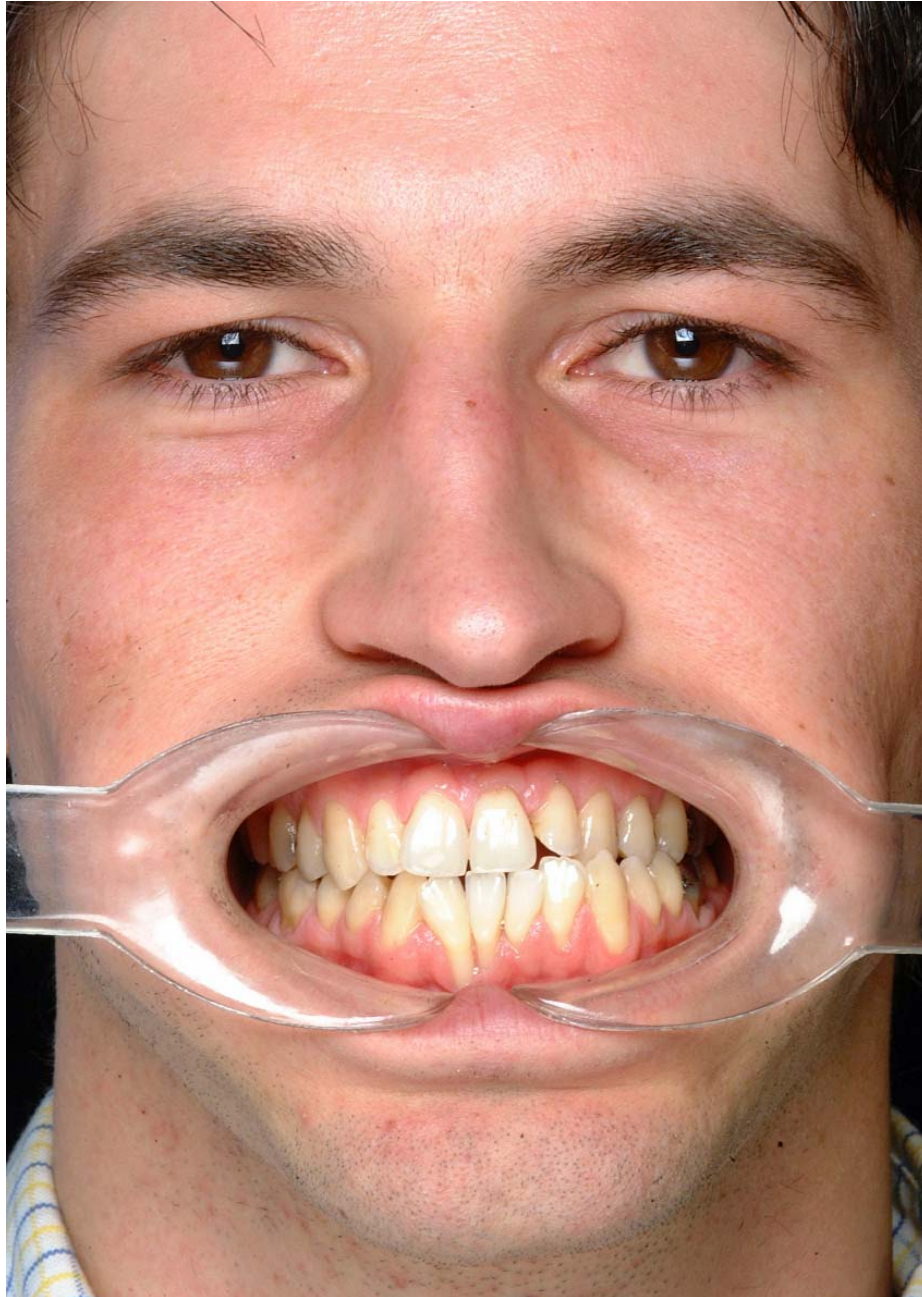

Clinical case n° 3
Fig. 3-12 with mouthretractors